## Improving erection function.

#### Prof. Phillip D Stricker















## NVB Preservation

Selective High Fascial Release

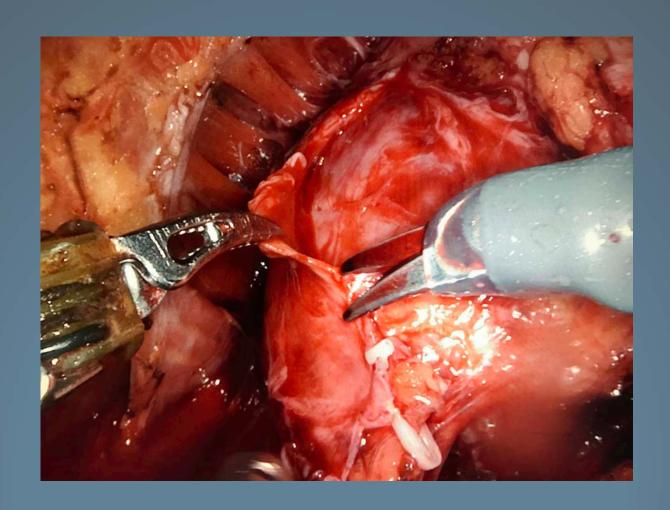

#### NVB Preservation

Skills including Antegrade and retrograde nerve dissection are optimal to address all clinical scenarios. Leave the most difficult nerve dissection till last

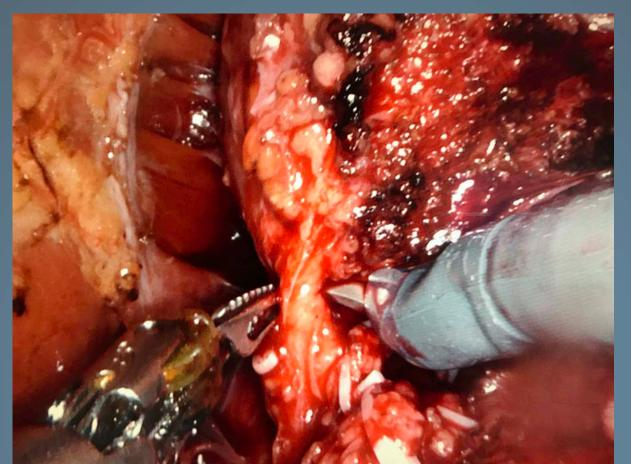

## Seminal vesicles handling

- Tip of seminal vesicles are close to NVB.
- Avoid lateral cautery.
- Use Hemo-Loc clips
- (5mm).

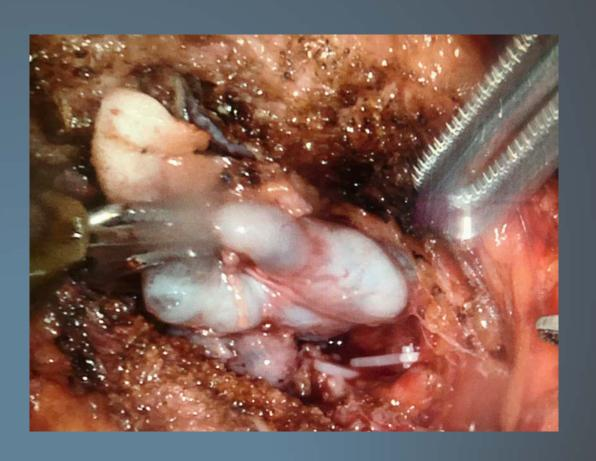

#### Vascular Supply

• Preserve arterial supply.

• Accessory Pudendal Artery. (In 30% op pts. 75% Apical and 25% Lateral).

Internal Iliac branches during ELND.

Vascular Supply

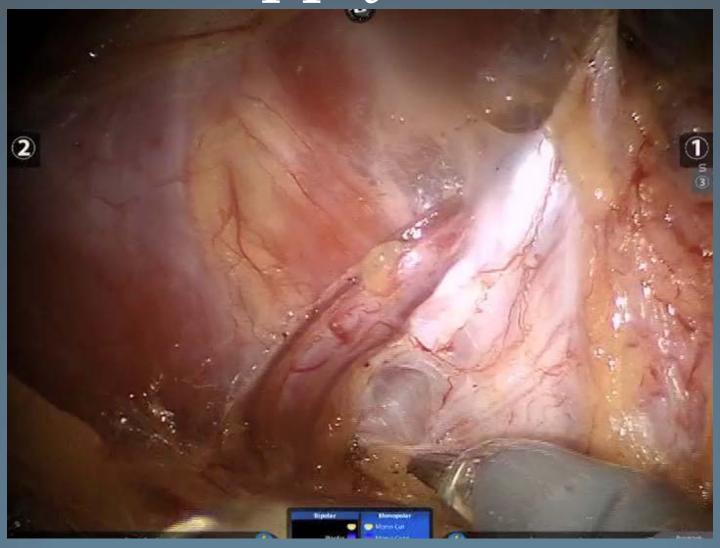

# Venous plane nerve dissection

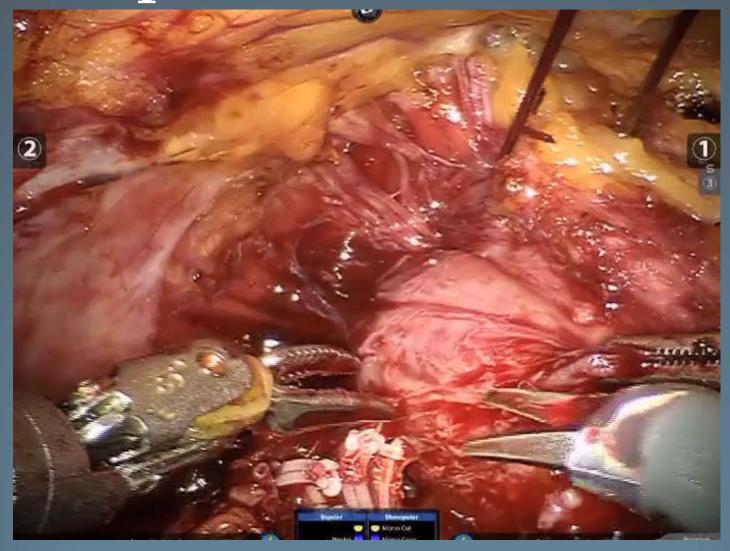

#### Incremental nerve sparing

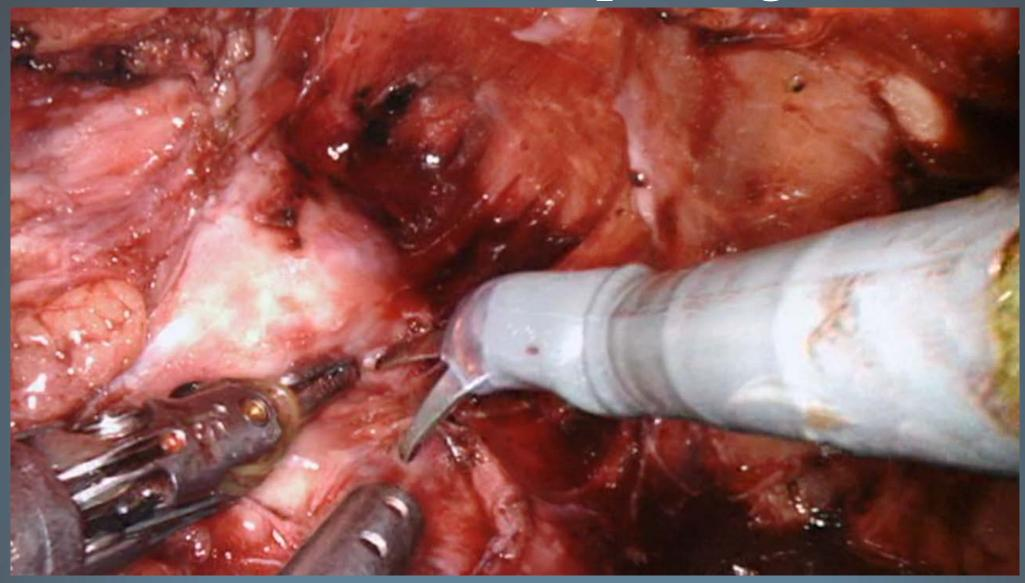

#### Intrafascial after Multiple Biopsies

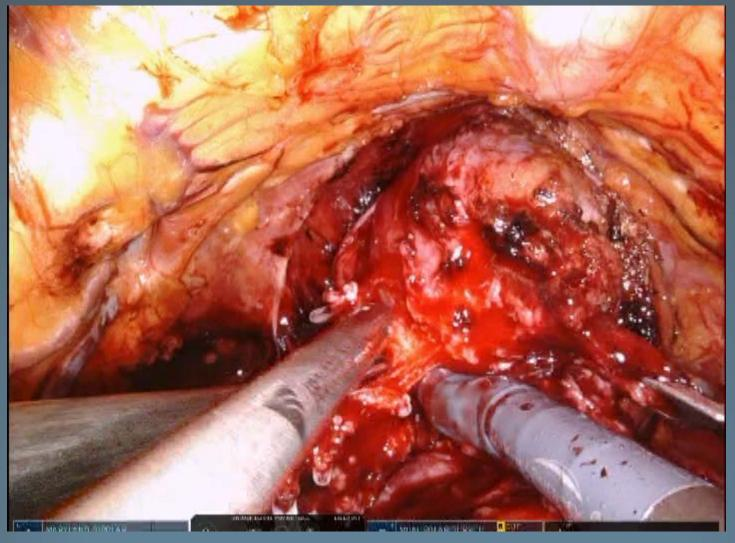

# Thank You

